WHTA Mini-Tutes 2013



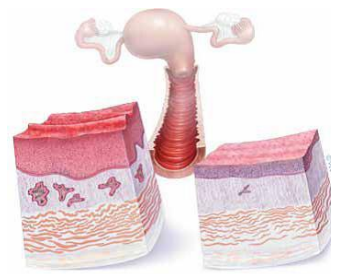

Identifying Urogenital Atrophy – Low Oestrogen

PURPOSE OF MINI-TUTE

To understand the clinical importance of identifying women with atrophy of the vaginal tissues, and understand the change of appearance of the external urethral meatus in the presence of severe urogenital atrophy.

DURATION 3min 11sec

LINK <http://www.educreations.com/lesson/view/identifying-reproductive-tract-and-lut-atrophy-due/3708313/?s=8HyH0p&ref=app>
